



EDITORIAL

- 4 Millenials in Medicine: Tradition and Disruption
Lapeña JF

ORIGINAL ARTICLES

- 6 *Ehretia Microphylla (Tsaang Gubat)* versus Loratadine as Treatment for Allergic Rhinitis: A Randomized Controlled Trial
Umali FAC, Chua AH
- 11 Hungry Bone Syndrome (HBS) in Patients Operated for Primary Hyperparathyroidism (PHPT): A Six-Year Experience
Padilla-Baraoidan RZM, Capuli-Isidro MJ, Cudal BIB, Embestro-Pontillas AA
- 17 Prevalence and Reasons for Non-Follow-Up of Newborns with "Refer" Results on Initial Hearing Screening
Ong KMC, Cruz TLG, Grullo PER
- 22 Thyroid Gland Invasion in Laryngeal Carcinoma
Vitamog MC, Castaneda SS
- 25 Risk Factors for Recurrent Papillary Thyroid Carcinoma
Gloria JDL, Pontejas AQY, Grullo PER
- 30 An Initial Overview of Management and Treatment Outcomes for Head and Neck Hemangiomas
Fernandez RU
- 34 Oral Propranolol Therapy for Benign Capillary Hemangiomas in a Series of Adult and Pediatric Patients
Dimaguila GAC, Samson ES

CASE REPORTS

- 38 Basal Cell Carcinoma, Odontogenic Cysts, Brain and Skeletal Abnormalities (Gorlin Goltz Syndrome) in a 46-Year-Old Woman
Magbuhat DCD, Matsuo JMS, de la Cruz RAR
- 43 Unilateral Tonsillar Hypertrophy in a 4-Year-Old Girl with Focal Dermal Hypoplasia (Goltz Syndrome)
Ong JEL, Barrientos CMAG, Cruz ETS
- 47 Late-onset Anterolateral Thigh Free Flap Failure in Buccal Carcinoma Reconstruction
Mendoza DJC, Nieves CS, Castañeda SS
- 51 Supernumerary Nostril in a 15-Year-Old Girl
Lluisma ACP

FEATURED GRAND ROUNDS

- 55 A Second Branchial Cleft Cyst Presenting as a Dumbbell-Shaped Anterior Neck Mass
Sunga ABG, Castañeda SS

FROM THE VIEWBOX

- 58 Unilateral Horizontal Semicircular Canal Malformation Causing Recurrent Vertigo
Yang NW

UNDER THE MICROSCOPE

- 60 Sinonasal Tract Meningioma
Rivera JP, Carnate JM

LETTER TO THE EDITOR

- 62 Total Thyroidectomy From a Patient's Perspective
Villafuerte CV

PASSAGES

- 65 Joseph Anthony R. Rivera, MD (1980-2016)
Gelera JE



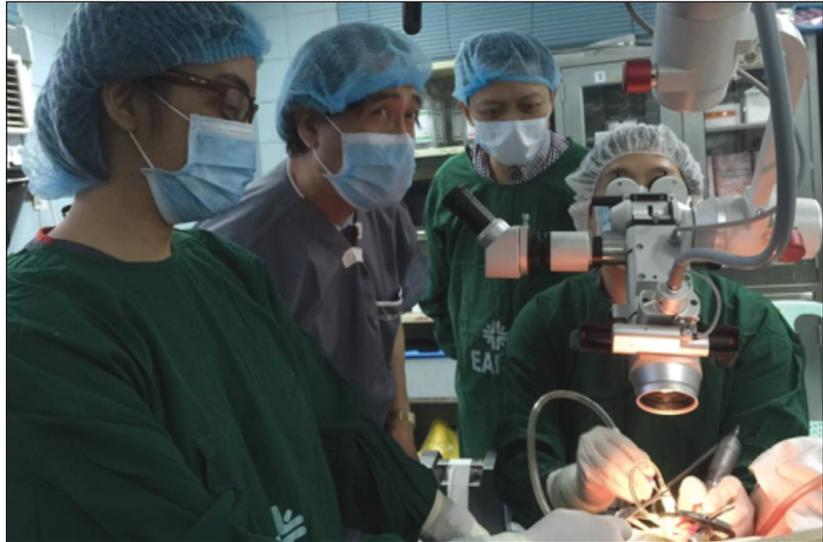

- Millenials in Medicine: Tradition and Disruption
- Ehretia Microphylla (Tsaang Gubat)* versus Loratadine as Treatment for Allergic Rhinitis: A Randomized Controlled Trial
- Hungry Bone Syndrome (HBS) in Patients Operated for Primary Hyperparathyroidism (PHPT): A Six-Year Experience
- Prevalence and Reasons for Non-Follow-Up of Newborns with "Refer" Results on Initial Hearing Screening
- Thyroid Gland Invasion in Laryngeal Carcinoma
- Risk Factors for Recurrent Papillary Thyroid Carcinoma
- An Initial Overview of Management and Treatment Outcomes for Head and Neck Hemangiomas
- Oral Propranolol Therapy for Benign Capillary Hemangiomas in a Series of Adult and Pediatric Patients
- Basal Cell Carcinoma, Odontogenic Cysts, Brain and Skeletal Abnormalities (Gorlin Goltz Syndrome) in a 46-Year-Old Woman
- Unilateral Tonsillar Hypertrophy in a 4-Year-Old Girl with Focal Dermal Hypoplasia (Goltz Syndrome)
- Late-onset Anterolateral Thigh Free Flap Failure in Buccal Carcinoma Reconstruction
- Supernumerary Nostril in a 15-Year-Old Girl
- A Second Branchial Cleft Cyst Presenting as a Dumbbell-Shaped Anterior Neck Mass
- Unilateral Horizontal Semicircular Canal Malformation Causing Recurrent Vertigo
- Sinonasal Tract Meningioma
- Total Thyroidectomy From a Patient's Perspective
Joseph Anthony R. Rivera, MD (1980-2016)

COVER IMAGES



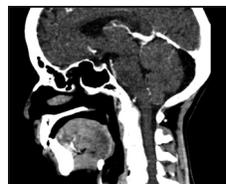

"Contrast-enhanced cranial CT scans, sagittal views, showing calcification of falx cerebri and tentorium cerebelli"
Samsung Galaxy S7 Edge
By Diane Clarice D. Magbuhat, MD



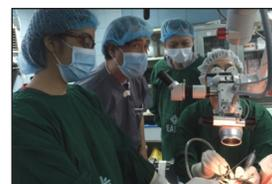

"Practical Exams"
Canon 5D Mark II + EF 70-200L
By Rene Louie C. Gutierrez, MD



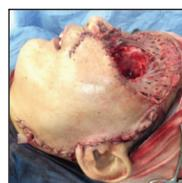

"Intraoperative picture, cervicofacial flap and STSG"
Samsung Galaxy S7 Edge
By Diane Clarice D. Magbuhat, MD



"Tranquility"
Canon 5D Mark II + EF 70-200L
By Rene Louie C. Gutierrez, MD



"Microlaryngeal Surgery"
20"x25" Oil on Canvas
By Mariano B. Caparas, MD