



EDITORIAL

- 4 **Hubris, Humility and Healing**
Lapeña JF

ORIGINAL ARTICLES

- 6 **Low Frequency Ultrasound in Chronic Rhinosinusitis with Nasal Polyposis and Recovery after Endoscopic Sinus Surgery: A Randomized Controlled Trial**
De Castro RB, Cruz-Daylo MAB, Jardin MLA
- 14 **Bleeding Time Using *Moringa Oleifera* (Malunggay) Leaf Extract versus Saline Control in a Rabbit Epistaxis Model: A Randomized Controlled Trial**
Caballero PLG, Cachuela JE
- 17 **Traumatic Perforation of the Tympanic Membrane: Etiologies and Risk Factors for Healing and Intervention**
Sannigrahi R, Ghosh D, Saha J, Basu SK
- 23 **Fibular Dimensions for Mandibular Reconstruction among Filipinos**
Muñoz NP, Fernando AF, Castañeda SS
- 27 **Demographic Profile and Risk Factors of Patients with Benign Vocal Fold Lesions Diagnosed through Laryngeal Videoendoscopy and Stroboscopy**
Chan TCP, Fortuna MCS, Enriquez PS
- 30 **Laryngeal Cancer Neck Node Metastasis: Patterns of Spread**
Austria MJDG, Roldan RA
- 33 **Diagnostic-to-Treatment Interval and Disease Progression among Head and Neck Cancer Patients Undergoing Surgery**
Lapiña GF, Castañeda SS

CASE REPORTS

- 37 **Capillary Hemangioma of the Temporal Bone**
Fernando JZ, Ricalde RR
- 41 **Proboscis Lateralis with Rhinosinusitis**
Vera Cruz LMN, Vicente GM
- 44 **An Impacted Live Fish in the Oropharynx of an 8-Year-Old Child**
Joson SN, Almazan NA, Cruz MGY
- 47 **Tuberculosis of the Thyroid**
Fabito EF, Tipayno-Lubos MJ, Ayahao FD

SURGICAL INNOVATIONS AND INSTRUMENTATION

- 51 **Optical Myringotomy Knife**
De Leon RO, Amable JPM

FEATURED GRAND ROUNDS

- 55 **Peripheral T-Cell Lymphoma Presenting as an Auricle Mass**
Mendoza VMM, Perez De Tagle JRV, Fernando AF

FROM THE VIEWBOX

- 57 **Intracranial Complications of Acute Sinusitis on Brain CT**
Bickle IC

UNDER THE MICROSCOPE

- 59 **Middle Ear Paraganglioma**
Carnate JM, Te VG, Encinas-Latoy MAM



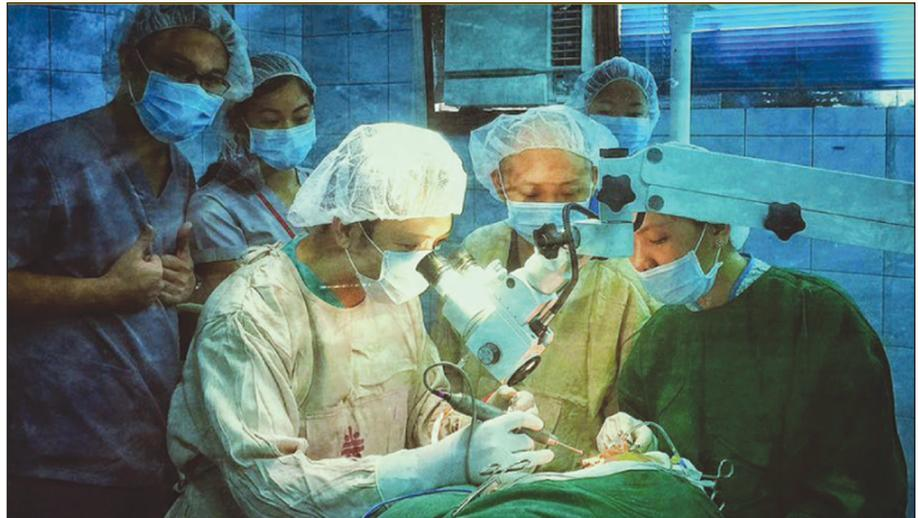

- Hubris, Humility and Healing
- Low Frequency Ultrasound in Chronic Rhinosinusitis with Nasal Polyposis and Recovery after Endoscopic Sinus Surgery: A Randomized Controlled Trial
- Bleeding Time Using *Moringa Oleifera* (Malunggay) Leaf Extract versus Saline Control in a Rabbit Epistaxis Model: A Randomized Controlled Trial
- Traumatic Perforation of the Tympanic Membrane: Etiologies and Risk Factors for Healing and Intervention
- Fibular Dimensions for Mandibular Reconstruction among Filipinos
- Demographic Profile and Risk Factors of Patients with Benign Vocal Fold Lesions Diagnosed through Laryngeal Videoendoscopy and Stroboscopy
- Laryngeal Cancer Neck Node Metastasis: Patterns of Spread
- Diagnostic-to-Treatment Interval and Disease Progression among Head and Neck Cancer Patients Undergoing Surgery
- Capillary Hemangioma of the Temporal Bone
- Proboscis Lateralis with Rhinosinusitis
- An Impacted Live Fish in the Oropharynx of an 8-Year-Old Child
- Tuberculosis of the Thyroid
- Optical Myringotomy Knife
- Peripheral T-Cell Lymphoma Presenting as an Auricle Mass
- Intracranial Complications of Acute Sinusitis on Brain CT
- Middle Ear Paraganglioma

COVER IMAGES



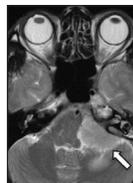

"T2-weighted MRI image in the axial plane at the level of the left internal auditory canal showing a large cerebellopontine angle tumor with mass effect on the adjacent pons and left cerebellar hemisphere"
By Nathaniel W. Yang, MD



"Harvest"
Paintography
Canon 5D Mark II + EOS 17-40mm f4 L
Photomanipulation:
Adobe Photoshop CC
By Rene Louie C. Gutierrez, MD



"Woman Who Is About to Dance"
10" x 14"
Oil on Canvas
By Camille Sidonie A. Espina, MD



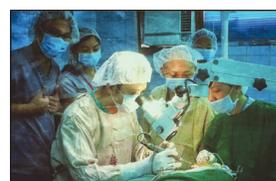

"Mastoidectomy"
By Heidi Jesse A. Moya, MD



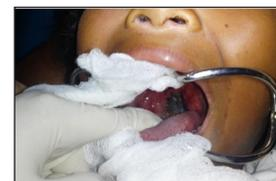

From "An Impacted Live Fish in the Oropharynx of an 8-Year-Old Child: Application of Jennings retractor, and depression of the tongue with a gloved finger reveals more of the fish" By Melanie Grace Y. Cruz, MD