



**EDITORIAL**

- 4 Blood and Foliage: Coral Red and Jade Green  
Lapeña JF

**COMMENTARY**

- 6 Recommendations for Social Media Use in Hospitals and Health Care Facilities  
Patdu, ID

**ORIGINAL ARTICLES**

- 10 Effects of Dexamethasone versus Saline-Impregnated Nasal Packing on the Postoperative Outcome of Patients with Chronic Rhinosinusitis and Nasal Polyps after Endoscopic Sinus Surgery: A Randomized Controlled Trial  
Promentilla SMA, Onofre RDC, Campomanes BSA.
- 14 Arnica Montana and Blood Loss, Surgical Field Bleeding and Operative Time in Endoscopic Sinus Surgery: A Randomized-Controlled Trial  
Salinas MLT, Bato CRE
- 17 Quality of Life after FESS among Patients with Nasal Polyps Using the NOSE Questionnaire Translated in Filipino (NOSE-Ph)  
Macasaet MAV, Cruz ETS
- 22 Vocal Fold Paralysis with Intraoperative Recurrent Laryngeal Nerve Identification versus Non-Identification of Recurrent Laryngeal Nerve in Total Thyroidectomy: A Retrospective Cohort Study  
Formanez AJ.
- 26 Clinical Profile of Patients with Laryngotracheal Stenosis in a Tertiary Government Hospital  
Arriola ACP, Chua AH.
- 31 An Initial Survey of Septorhinoplasty in Crooked Nose Deformities  
Villafuerte CV, Dy AES, Lapeña JF
- 35 Prevalence of Nasopharyngeal Carcinoma among Patients with Nasopharyngeal Mass in a Philippine Tertiary Training Hospital  
Lara HHR, Monroy A

**CASE REPORTS**

- 39 Congenital Oval Window Aplasia: An Unusual Cause of Conductive Hearing Loss in an Adult  
Chiong CM, Mercado-Evasco RT, Chiong A, Perez ME, Abes FL, Chan AL.
- 45 Recurrent Epistaxis from a Post-Traumatic Infraorbital Artery Pseudoaneurysm  
Pascual MVP, Alonzo DM.
- 48 Tumoral Calcinosis in Secondary Hyperparathyroidism  
Bautista RLS, Lopa RAB, Cabungcal ACA, De La Cruz APC, Lo TEN.
- 53 Mandibular Ameloblastoma with Lung Metastasis 10 Years after Resection  
Siy Rabo JJ, Carpella AB, Guevara ES, Romualdez JA.

**SURGICAL INNOVATIONS AND INSTRUMENTATION**

- 57 Naso-Glabello-Frontal Advancement Reconstruction for Chondroid Syringoma of the Nasal Tip  
Tangco IV, Ayahao FD.

**FEATURED GRAND ROUNDS**

- 61 Cytopathologic Herpes Simplex Virus Features in Laryngeal Squamous Cell Carcinoma  
Devillers-Mendoza D, Chang JV.

**FROM THE VIEWBOX**

- 65 Olfactory Neuroblastoma  
Bickle IC

**UNDER THE MICROSCOPE**

- 67 Glomangiopericytoma: The Sinonasal Mimic of Soft Tissue Hemangiopericytoma  
Villanueva EQ, Carnate JM.



- Blood and Foliage: Coral Red and Jade Green
- Recommendations for Social Media Use in Hospitals and Health Care Facilities
- Effects of Dexamethasone versus Saline-Impregnated Nasal Packing on the Postoperative Outcome of Patients with Chronic Rhinosinusitis and Nasal Polyps after Endoscopic Sinus Surgery: A Randomized Controlled Trial
- Arnica Montana and Blood Loss, Surgical Field Bleeding and Operative Time in Endoscopic Sinus Surgery: A Randomized-Controlled Trial
- Quality of Life after FESS among Patients with Nasal Polyps Using the NOSE Questionnaire Translated in Filipino (NOSE-Ph)
- Vocal Fold Paralysis with Intraoperative Recurrent Laryngeal Nerve Identification versus Non-Identification of Recurrent Laryngeal Nerve in Total Thyroidectomy: A Retrospective Cohort Study
- Clinical Profile of Patients with Laryngotracheal Stenosis in a Tertiary Government Hospital
- An Initial Survey of Septorhinoplasty in Crooked Nose Deformities
- Prevalence of Nasopharyngeal Carcinoma among Patients with Nasopharyngeal Mass in a Philippine Tertiary Training Hospital
- Congenital Oval Window Aplasia: An Unusual Cause of Conductive Hearing Loss in an Adult
- Recurrent Epistaxis from a Post-Traumatic Infraorbital Artery Pseudoaneurysm
- Tumoral Calcinosis in Secondary Hyperparathyroidism
- Mandibular Ameloblastoma with Lung Metastasis 10 Years after Resection
- Naso-Glabello-Frontal Advancement Reconstruction for Chondroid Syringoma of the Nasal Tip
- Cytopathologic Herpes Simplex Virus Features in Laryngeal Squamous Cell Carcinoma
- Olfactory Neuroblastoma
- Glomangiopericytoma: The Sinonasal Mimic of Soft Tissue Hemangiopericytoma

**COVER IMAGES**



Rood screen in the 14th-century gothic *Église Saint-Pierre-Le-Jeune*, Strasbourg, France. Note the predominantly red and green colors, and elaborate paintings.  
By José Florencio F. Lapeña, MD



"What's in a name? That which we call a rose by any other word would smell as sweet".  
From Romeo and Juliet, Shakespeare [cited 2016 Jun 3]. Available from: <https://www.pinterest.com/pin/74731675041179561/>  
By Elmo R. Lago, MD



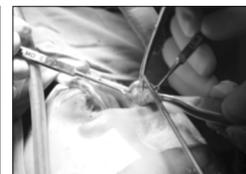

"Giving Hope"  
By Ricky L. Ramirez, Jr., MD



"Emergency Room at 12 Midnight"  
11.5" x 16.5"  
Acrylic on Harborboard  
By Mariano B. Caparas, MD



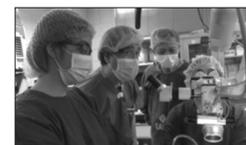

"Practicals"  
By Rene Louie C. Gutierrez, MD