EDITORIAL
4 **Research and the Philippine Journal of Otolaryngology Head and Neck Surgery: Engaging Artificial Intelligence and Evading Natural Dumbification**
Lapeña JFF

GUEST EDITORIAL
6 **Critical Condition: What Are We Doing About Nuclear War?**
Abbasi K, Ali P, Barbour V, Birch M, Bivens M, Blum I, Bonilla-Escobar FJ, Horton R, Juva K, Lapeña JF Jr., Naumova EN, Ruff T, Sahni P, Trushina O, Tumwine J, Villanueva T, Yonga P, Zielinski C

ORIGINAL ARTICLES
8 **Validity and Reliability of the Filipino Simplified Tinnitus Handicap Inventory in Evaluating Quality of Life Among Adult Filipino Hospital Staff at the Rizal Medical Center**
Esguerra JM, Artates AMV, Grullo PER

12 **Characteristics of Hearing Loss, Treatment Course and Hearing Outcomes of *Streptococcus Suis* Meningitis: A Case Series of Four Patients**
Pascua KCRM, Garcia-Elgincolin MCM, Zabala RS, Cesar PES

20 **Development of a Simplified 12-Odor Santo Tomas Smell Identification Test**
Ng CJC, Crizaldo LPR, Chua RU

30 **Structured Histopathologic Profile of Chronic Rhinosinusitis with Nasal Polyposis In Filipino Adult Patients Managed with Endoscopic Sinus Surgery at the Philippine General Hospital: A Retrospective Study**
Lapitan HS, Dy PMR, Ilustre GMS, Tan AKNG, Lopa RAB, Carnate JM

35 **Concordance of Age-Based, Height-Based and Weight-Based Tracheal Tube Estimates with Actual Tracheal Tube Size in Children Undergoing Tracheostomy**
Perdon-Chan LRD, Roasa FV

40 **Utility of Surgeon-Performed Ultrasound in an Otorhinolaryngology-Head and Neck Surgery Residency Training Program: A Single Institution Analysis**
Ampoloquio DV, Capuz MKA

CASE REPORTS
47 **Glomangiopericytoma in a 17-Year-Old Filipino Woman: A Case Report**
Monteverde MRQ, Ureta RMK, Samson ES

51 **Resurfacing a Dehiscent High Riding Jugular Bulb with Autologous Platelet Rich Fibrin-Enforced Tragal Cartilage for Debilitating Pulsatile Tinnitus in a 29-Year-Old Filipino Woman: A Case Report**
Kawi JMAB

SURGICAL INNOVATIONS AND INSTRUMENTATION
55 **The Dual Doorway Technique for a Masticator Space Tumor in a 13-Year-Old Boy: Combining Deep Subfascial Temporal and Transoral Maxillary Vestibular Approaches**
Torres-Valenzuela GK, Austria MJ, Santos RM, Malahito RR

FEATURED GRAND ROUNDS
60 **When Bone Forms Beyond Bone: An Otologic Diagnostic Dilemma in a 28-Year-Old Woman with Fibrodysplasia Ossificans Progressiva (Stone Man Syndrome)**
Barrera MAP, Ansorge CQ, Ligon JME, Samson ES

FROM THE VIEWBOX
63 **When "No Abnormality Seen" Means "Cannot See": Non-Diagnostic Temporal Bone CT in Suspected Superior Semicircular Canal Dehiscence**
Yang NW

UNDER THE MICROSCOPE
65 **Lingual Cyst with Respiratory Epithelium**
Bandico JH, Chang AMV

PRACTICE PEARLS
67 **Robotic Excision of a Parapharyngeal Pleomorphic Adenoma: Pushing the Limits of Size**
Solidum-Dela Rosa JGN, Tan NRC, Cabungcal ACA

PASSAGES
73 **Romeo Raul C. Valles, MD (1957-2026)**
Yabut CAP

74 **FULL MANY A GEM: The Quiet Brilliance and Noble Service of Dr. Ciriaco B. Gato, Jr. (1959-2026)**
Gato-Suzara PJB, Gato GMB

75 **Mary Cons T. Dugay, MD (1973-2026)**
Rosimo GT

CAPTOONS
76 **DokNet's World**
Billones WU



Research and the Philippine Journal of Otolaryngology-Head and Neck Surgery: Engaging Artificial Intelligence and Evading Natural Dumbification
Critical Condition: What Are We Doing About Nuclear War?
Validity and Reliability of the Filipino Simplified Tinnitus Handicap Inventory in Evaluating Quality of Life Among Adult Filipino Hospital Staff at the Rizal Medical Center
Characteristics of Hearing Loss, Treatment Course and Hearing Outcomes of *Streptococcus Suis* Meningitis: A Case Series of Four Patients
Development of a Simplified 12-Odor Santo Tomas Smell Identification Test
Structured Histopathologic Profile of Chronic Rhinosinusitis with Nasal Polyposis In Filipino Adult Patients Managed with Endoscopic Sinus Surgery at the Philippine General Hospital: A Retrospective Study
Concordance of Age-Based, Height-Based and Weight-Based Tracheal Tube Estimates with Actual Tracheal Tube Size in Children Undergoing Tracheostomy
Utility of Surgeon-Performed Ultrasound in an Otorhinolaryngology-Head and Neck Surgery Residency Training Program: A Single Institution Analysis
Glomangiopericytoma in a 17-Year-Old Filipino Woman: A Case Report
Resurfacing a Dehiscent High Riding Jugular Bulb with Autologous Platelet Rich Fibrin-Enforced Tragal Cartilage for Debilitating Pulsatile Tinnitus in a 29-Year-Old Filipino Woman: A Case Report
The Dual Doorway Technique for a Masticator Space Tumor in a 13-Year-Old Boy: Combining Deep Subfascial Temporal and Transoral Maxillary Vestibular Approaches
When Bone Forms Beyond Bone: An Otologic Diagnostic Dilemma in a 28-Year-Old Woman with Fibrodysplasia Ossificans Progressiva (Stone Man Syndrome)
When "No Abnormality Seen" Means "Cannot See": Non-Diagnostic Temporal Bone CT in Suspected Superior Semicircular Canal Dehiscence
Lingual Cyst with Respiratory Epithelium
Robotic Excision of a Parapharyngeal Pleomorphic Adenoma: Pushing the Limits of Size
Romeo Raul C. Valles, MD (1957-2026)
FULL MANY A GEM: The Quiet Brilliance and Noble Service of Dr. Ciriaco B. Gato, Jr. (1959-2026)
Mary Cons T. Dugay, MD (1973-2026)
DokNet's World

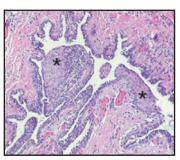
COVER IMAGES



"Cervical Fusion in a patient with Fibrodysplasia Ossificans Progressiva"
X-Ray Image
By Mark Allen P. Barrera, MD



"Tonsillectomy"
Fujifilm X-T5
By Neil Louis L. Apale, MD



"A taste of histology in an unusual site: lingual cyst lined by repiratory epithelium"
iPhone 14 through the microscope eyepiece under 200x magnification
By Ann Margaret V. Chang, MD



"Butterfly"
Fujifilm X-T5
By Neil Louis L. Apale, MD



"Still Life"
Acrylic on Canvas
25 x 19 inches
By Camille Sidonie A. Espina, MD